













The role of bacterial skin infections in atopic dermatitis: expert statement and review from the International Eczema Council Skin Infection Group

H. Alexander ¹, A.S. Paller ², C. Traidl-Hoffmann ^{3,4}, L.A. Beck ⁵, A. De Benedetto ⁶, S. Dhar ⁷, G. Girolomoni ⁸, A.D. Irvine ^{9,10,11}, P. Spuls ¹², J. Su ¹³, J.P. Thyssen ¹⁴, C. Vestergaard ¹⁵, T. Werfel ¹⁶, A. Wollenberg ¹⁷, M. Deleuran ¹⁵ and C. Flohr ¹

¹Unit for Population-Based Dermatology Research, St John's Institute of Dermatology, Guy's and St Thomas' NHS Foundation Trust and King's College London, London SE1 7EH, U.K.

²Departments of Dermatology and Pediatrics, Northwestern University Feinberg School of Medicine, Chicago, IL, U.S.A.

³Chair and Institute of Environmental Medicine, UNIKA-T, Technical University of Munich and Helmholtz Zentrum München, Augsburg, Germany

⁴CK-CARE, Christine Kühne Center for Allergy Research and Education, Davos, Switzerland

⁵Department of Dermatology, University of Rochester Medical Center, Rochester, NY, U.S.A.

⁶Department of Dermatology, College of Medicine, University of Florida, Gainesville, FL, U.S.A.

⁷Department of Pediatric Dermatology, Institute of Child Health, Kolkata, India

⁸Department of Medicine, Section of Dermatology and Venereology, University of Verona, Verona, Italy

⁹Department of Clinical Medicine, Trinity College Dublin, Dublin, Ireland

¹⁰Dermatology, Children's Health Ireland, Dublin, Ireland

¹¹National Children's Research Centre, Dublin, Ireland

¹²Department of Dermatology, Amsterdam Public Health, Infection and Immunity, Amsterdam UMC, University of Amsterdam, Amsterdam, the Netherlands

¹³Departments of Dermatology and Paediatrics, Murdoch Children's Research Institute, University of Melbourne and Monash University, Eastern Health, Melbourne, VIC, Australia

¹⁴Department of Dermatology and Allergy, Herlev-Gentofte Hospital, Hellerup, Denmark

¹⁵Department of Dermatology, Aarhus University Hospital, Aarhus, Denmark

¹⁶Department of Dermatology and Allergy, Hannover Medical School, Hannover, Germany

¹⁷Department of Dermatology and Allergology, Ludwig Maximilian University, Munich, Germany

Summary

Correspondence

Carsten Flohr.

E-mail: carsten.flohr@kcl.ac.uk

Accepted for publication

24 October 2019

Funding sources

C.F. holds a National Institute for Health Research (NIHR) Career Development Fellowship (CDF-2014-07-037). He is also supported by the NIHR Biomedical Research Centre based at Guy's and St Thomas' NHS Foundation Trust and King's College London. Corporate sponsorship was provided to the International Eczema Council by AbbVie, Amgen, Asana, Celgene, Chuqai, Dermavant, Dermira, Eli Lilly, Galderma, Incyte, LEO Pharma, Kyowa Kirin, Novartis, Pierre Fabre, Pfizer, Sanofi Genzyme, Regeneron Pharmaceuticals, Sienna and Valeant. The sponsors had no influence on the content and viewpoints in this article. The cost of publication was covered by the International Eczema Council.

Conflicts of interest

Conflicts of interest statements can be found in the Appendix.

Patients with atopic dermatitis (AD) have an increased risk of bacterial skin infections, which cause significant morbidity and, if untreated, may become systemic. *Staphylococcus aureus* colonizes the skin of most patients with AD and is the most common organism to cause infections. Overt bacterial infection is easily recognized by the appearance of weeping lesions, honey-coloured crusts and pustules. However, the wide variability in clinical presentation of bacterial infection in AD and the inherent features of AD – cutaneous erythema and warmth, oozing associated with oedema, and regional lymphadenopathy – overlap with those of infection, making clinical diagnosis challenging. Furthermore, some features may be masked because of anatomical site- and skin-type-specific features, and the high frequency of *S. aureus* colonization in AD makes positive skin swab culture of suspected infection unreliable as a diagnostic tool. The host mechanisms and microbial virulence factors that underlie *S. aureus* colonization and infection in AD are incompletely understood. The aim of this article is to present the latest evidence from animal and human studies, including recent microbiome research, to define the clinical features of bacterial infections in AD, and to summarize our current understanding of the host and bacterial factors that influence microbial colonization and virulence.

DOI 10.1111/bjd.18643

Patients with atopic dermatitis (AD; also known as 'atopic eczema') have an increased risk of recurrent skin infections.^{1–4} *Staphylococcus aureus* is the most common infectious organism, although beta-haemolytic streptococci may also be involved.^{5–8}

The mechanisms underlying bacterial infection in AD are multifactorial and include both host and bacterial factors. The reduced skin barrier, cutaneous innate and adaptive immune abnormalities and trauma from scratching all contribute to the increased risk of skin infection.^{9–13} The host skin microbiota may play a role in protecting against *S. aureus* colonization and infection in patients with AD.^{14–17} Bacterial virulence factors, such as the superantigens, proteases and cytolytic phenol-soluble modulins (PSMs) secreted by *S. aureus*, cause skin inflammation and may also contribute to bacterial persistence and/or epithelial penetration and infection.^{12,18,19}

The complex interaction between bacteria and host results in wide variability in the clinical presentation of infection in AD and can make the diagnosis challenging. Cutaneous infection may be associated with concomitant AD flares, and the classic signs of infection (erythema, oozing and crusting and increased cutaneous warmth) are masked by similar clinical features of AD itself. Increases in erythema in individuals with darker skin types are more difficult to appreciate, making diagnosis yet more challenging. Pustules are an uncommon sign of bacterial infection in AD, but if present they can allow the diagnosis to be made with greater certainty. Diagnosis and management decisions are further complicated by the fact that the main causative organism, *S. aureus*, commonly colonizes even nonlesional, clinically unaffected AD skin, thus limiting the usefulness of bacterial cultures in identifying the causative organism.

Untreated bacterial skin infection in AD may become systemic and lead to life-threatening complications including sepsis, endocarditis and bone and joint infections.^{20–22} Despite the significant morbidity caused by bacterial skin infection in AD, there is a lack of consensus on how to define and treat associated bacterial colonization and infection. Although there are many diagnostic criteria for AD itself, there are no validated diagnostic criteria for infected AD.²³

The International Eczema Council, a group of approximately 100 experts in AD worldwide, has recently initiated a taskforce to define the role of bacterial skin infections and their management in AD through consensus statements in an effort to provide level D evidence. It is hoped that input from clinical experts will contribute to better defining the wide-ranging clinical presentations of *S. aureus* infection in AD and, more importantly, to identify better those who may benefit from existing or novel antimicrobial treatments. Based on a systematic search of the literature, including terms for AD and 'infection', 'bacteria', 'staphylococcus aureus' and 'microbiome' (detailed search strategy available on request), this narrative review defines the clinical features of bacterial infection in AD and our current understanding of the host and bacterial factors that influence microbial colonization and virulence.

Clinical features of bacterial skin infection in atopic dermatitis

The typical clinical signs of overt bacterial skin infection in AD are well recognized. More specific signs of *S. aureus* infection in AD lesions include weeping, honey-coloured crusts, and pustules, both interfollicular and follicular based (folliculitis) (Fig. 1a, b).^{6,24} Pustules are an uncommon feature of infection in AD, but may be associated with significant pruritus and even pain (Fig. 1c).²⁵ By contrast, beta-haemolytic streptococcal infection may present with well-defined, bright red erythema, thick-walled pustules and heavy crusting (Fig. 1d).^{7,26} In severe cases, cutaneous bacterial infection may cause abscesses – especially with methicillin-resistant *S. aureus* (MRSA) infection – fever and lymphadenopathy. A complication in diagnosing infection in AD is the common association with a disease flare. Features of flared AD (increased erythema, oedema, papulation, oozing and excoriation) can mask and/or resemble signs of infection.

Concomitant viral infection

Several nonbacterial infections can occur concomitantly with bacterial skin infection and can resemble bacterial infections, requiring consideration in the differential diagnosis. For instance, eczema herpeticum (EH) is caused by the local spread of herpes simplex virus, which favours AD lesional skin and is commonly observed in the context of an AD flare.²⁷ Early in the course of EH the characteristic skin lesions are superficial clusters of dome-shaped vesicles and/or small, round, punched-out erosions (Fig. 2a, b).²⁷ As the disease progresses, lesions may become superficially infected with *S. aureus* and may develop an impetiginized scale (Fig. 2c, d).¹² EH typically arises in involved AD skin, most frequently on the face, neck, upper trunk and antecubital/popliteal areas with AD, and is often accompanied by fever, malaise and lymphadenopathy.^{28,29} Moderate-to-severe AD, filaggrin loss-of-function mutation, a history of *S. aureus* skin infection, greater allergen sensitization and type 2 immunity are important risk factors for EH.^{30–32} Staphylococcal α -toxin and reductions in the tight junction protein claudin-1 result in greater epidermal spread of herpes simplex virus *in vitro*.^{33,34} This infection can spread rapidly and, in severe cases, may lead to keratoconjunctivitis and encephalitis.

Concomitant fungal colonization

Fungal colonization can also complicate the clinical picture of AD. For instance, *Malassezia* colonization is thought to drive inflammation in AD in a subset of patients who typically have dermatitis in areas with a high density of sebaceous glands (e.g. head, neck, and upper chest and back) (Fig. 3). This seborrhoeic distribution overlaps with, but is distinct from, the distribution of allergic contact dermatitis or airborne allergy, which typically involve the upper face, eyelids and periorbital

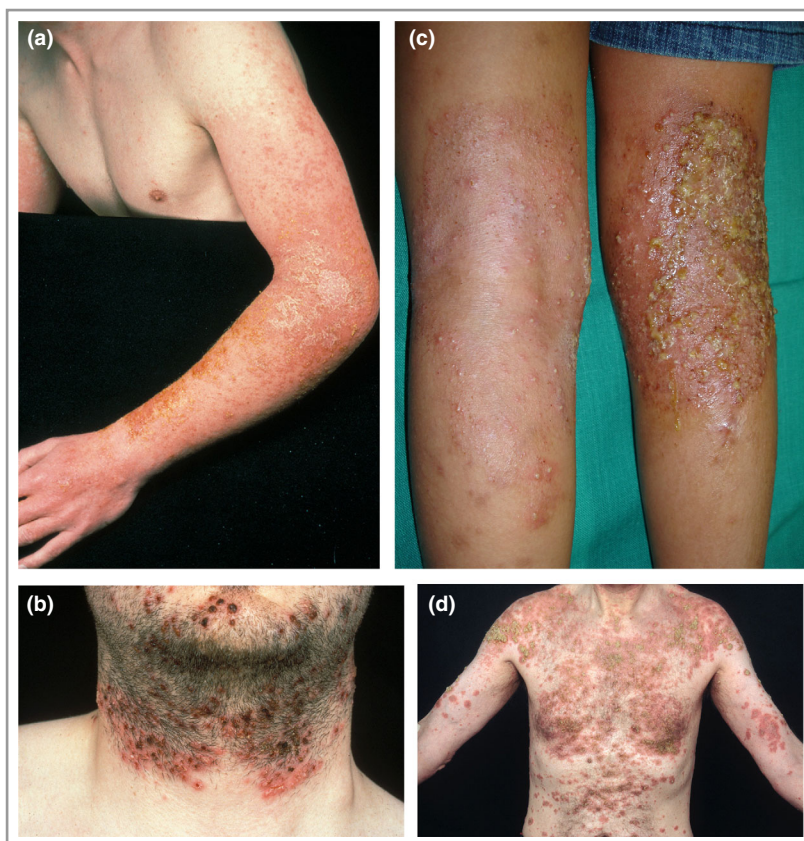

Fig 1. Clinical features of bacterial skin infection in atopic dermatitis. Clinical features of *S. aureus* infection in atopic dermatitis lesions include (a) weeping, honey-coloured crusts; (b) folliculitis; and (c) pustulation. (d) Beta-haemolytic streptococcal infection may present with well-defined bright red erythema.

regions, anterior neck, postauricular area and exposed areas on the arms. *Malassezia* is a commensal yeast. Although it is not more abundant on AD skin,³⁵ patients with AD are more frequently sensitized to *Malassezia*.^{36–38} In some patients, sensitization to yeast antigens induces autoreactivity to human proteins via molecular mimicry, leading to sustained skin inflammation.^{39,40} Cross-reactivity between *Malassezia*-specific IgE and *Candida albicans* has also been shown.⁴¹ A systematic review of the eight published randomized controlled trials evaluating the benefit of antifungal therapy found that five trials demonstrated a benefit from antifungal drugs and three trials found no benefit compared with placebo or standard therapy.³⁸

Bacterial skin infection in different ethnic skin types

There is wide variation in the clinical manifestation of AD in different ethnic groups. This may be a result of underlying genetic variation, which influences AD susceptibility and clinical presentation, inadequate early intervention because of masking of erythema in dark skin, and differences in both treatment response and environmental exposures.⁴² In dark-skinned individuals, perifollicular accentuation is often present and erythema appears violaceous and often muted (Fig. 4).^{43–45}

This can lead to poor recognition of inflammation, underestimation of disease severity and inadequate intervention. Patients with AD of African descent often have extensor disease rather than the characteristic flexural lesions.⁴⁵ Importantly, *S. aureus* strain differences, including variability in the presence of superantigen genes, has been shown between European American, African American and Mexican American patients with AD.⁴⁶

Methicillin-resistant *Staphylococcus aureus*

As in healthy people who are colonized by MRSA, patients with AD often have recurrent infections and disease flares that are resistant to standard treatment regimens (Fig. 5). The prevalence of MRSA skin colonization varies significantly with geographical location and study setting in both healthy and diseased populations. It is therefore difficult to compare accurately the prevalence of MRSA colonization between AD and healthy cohorts. For example, in the U.S.A. there is significant state-wide variation, with the rate of MRSA colonization varying between 0.3% and 13% in people with AD.^{3,47–49} In another study, 4–19% of children with AD from the U.K. and Ireland were found to be colonized with MRSA.^{50,51} The reported prevalence of MRSA colonization in

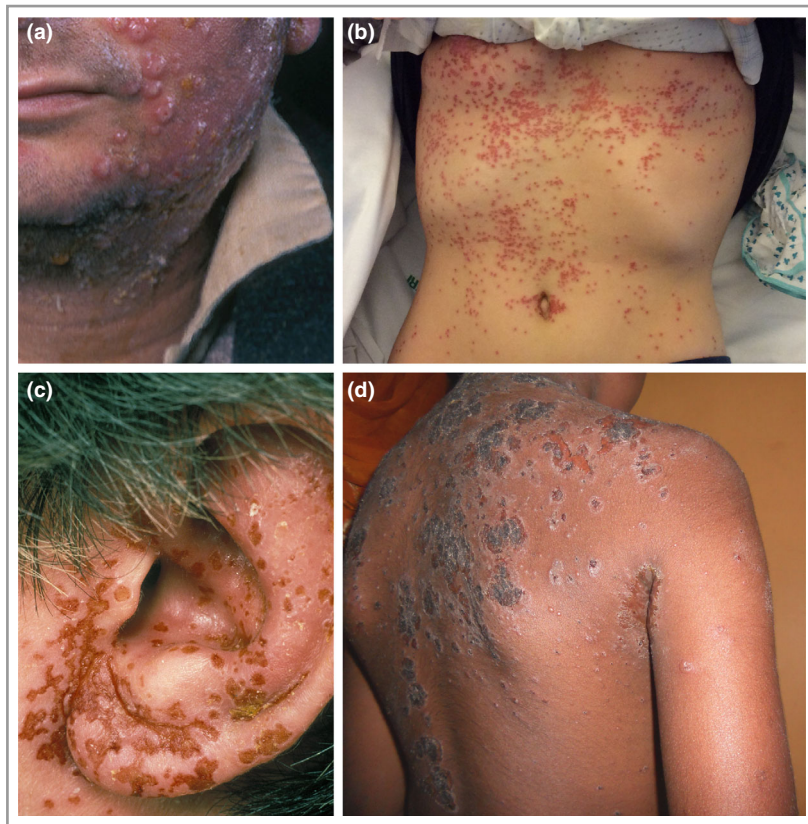

Fig 2. Clinical features of eczema herpeticum. (a, b) Early eczema herpeticum lesions are superficial clusters of dome-shaped vesicles and/or small, round, punched-out erosions. (c, d) As the disease progresses, the lesions commonly become superficially infected with *Staphylococcus aureus* and may have the characteristic impetiginized scale.



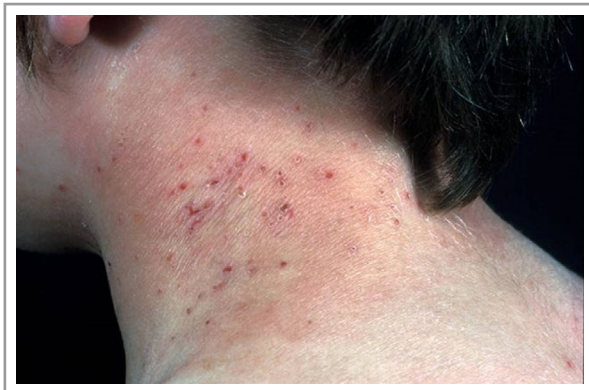

Fig 3. *Malassezia* colonization in atopic dermatitis, which may drive inflammation in patients who have head and neck dermatitis.

patients with AD in Sri Lanka is 8%, and in Korea 3–14%.^{52–55} A meta-analysis of MRSA colonization in the general population reported a prevalence of 0.2–7% worldwide.⁵⁶ The authors describe significant study heterogeneity. In a subgroup analysis that excluded people with prior healthcare contact, the prevalence of MRSA colonization was found to be very low (0.2%).

Although some studies suggest that MRSA colonization rates are higher in people with AD than in the general population, other studies have found much lower rates. For instance, a cross-sectional study of 200 patients with AD in Canada found MRSA in only one individual.⁵⁷ Similarly, children with AD from San Diego were found to have a lower rate of community-acquired MRSA colonization than the general outpatient paediatric population.⁵⁸ Further research is needed to understand the significance of MRSA in AD.

Staphylococcus aureus colonization in atopic dermatitis

Most patients with AD are colonized by *S. aureus*. A recent meta-analysis found that the pooled prevalence of *S. aureus* colonization of lesional AD skin is 70%, of nonlesional AD skin 39% and of the nares 62%.⁵⁹ However, the prevalence varies greatly across studies, from 22% to 99% in lesional skin and 3% to 79% in nonlesional skin.^{59–63} Most patients colonized by *S. aureus* do not exhibit overt signs of infection, and 10% of healthy individuals carry *S. aureus*.^{62,64}

Staphylococcus aureus colonization can be associated with three main clinical scenarios in AD: (i) stable or baseline AD without clinical evidence of overt infection; (ii) AD flare without

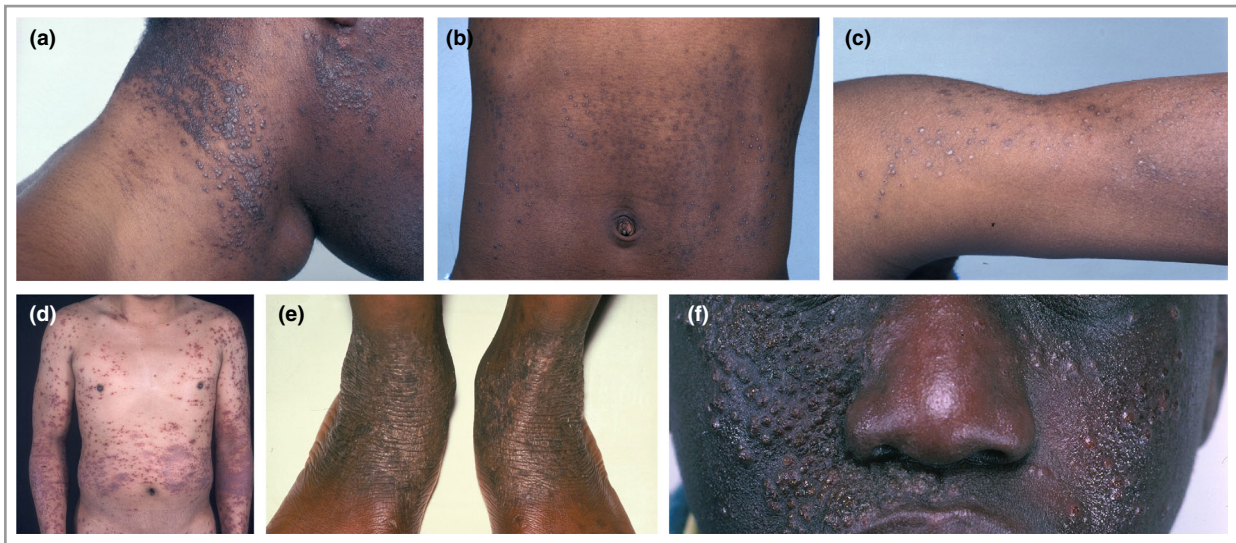

Fig 4. Atopic dermatitis in different ethnic skin types. In dark-skinned individuals perifollicular accentuation is often present in atopic dermatitis, and erythema appears violaceous.

clinical evidence of overt infection; and (iii) overtly infected AD with the classical symptoms as described above. Although antimicrobial therapy is clearly essential for patients with overtly infected AD, the clinical significance, recognition and management of *S. aureus* colonization without clinical evidence of infectious disease are not fully understood. Some studies show that patients with AD improve with topical and systemic antibiotic treatments, even without overt signs of secondary infection.^{65–70} However, other studies have found no clinical benefit of antibiotic treatment over corticosteroid therapy alone.^{63,71} A 2010 Cochrane review found no support for routine topical or systemic antistaphylococcal interventions in

AD that is not clinically infected, although the studies were generally short term and of poor quality.⁷²

It is likely that the density of *S. aureus* is more relevant than simply the presence of the bacteria. The density of *S. aureus* colonization correlates with the severity of AD.^{73–76} Williamson and Kligman used an early method of quantitative bacteriology to compare the effects of topical and systemic antibiotics on *S. aureus* in AD.⁷⁷ The detergent scrub technique was used on AD lesions to obtain bacterial samples, which were incubated before the *S. aureus* density was measured. They found that appreciable clinical improvement with antibiotic therapy occurred only in patients whose AD lesions were infected by *S. aureus* at a density of greater than 10^6 colony-forming units per cm^2 .^{61,68} Similarly, microbiome studies of paediatric patients with AD show that the relative abundance of *S. aureus* is associated with disease flares and correlates with severity.^{78–81}

In addition to bacterial abundance, there are several additional factors that determine whether *S. aureus* successfully colonizes the skin in AD and whether this results in clinically relevant infection. Casadevall and Pirofski described the ‘damage–response framework’ approach to microbial pathogenesis.^{82,83} The basic tenets of this concept are that host and microbe interact to create a spectrum of possible states, ranging from commensalism and colonization to disease. Disease results from damage to the host, which can come from the host response, the microbe or both. The damage–response framework defines infection as the acquisition of a microbe, but it does not necessarily mean the microbe is causing disease. Infection results in disease when the host–microbe interaction produces sufficient damage to become clinically apparent.⁸⁴

This approach is a framework that advances thinking beyond the classic microbe-centric Koch’s postulates that dominated microbiological thought for more than a century.



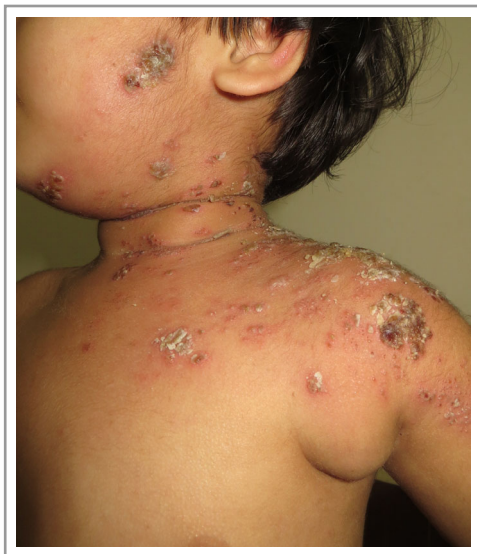

Fig 5. Methicillin-resistant *Staphylococcus aureus* infection in atopic dermatitis may cause recurrent flares that are resistant to standard treatment regimens.

It may be a useful approach for understanding the *S. aureus*–host interaction in AD and the range of clinical scenarios that can arise (Fig. 6). We have some understanding of the various bacterial and host factors that contribute during *S. aureus* infection in AD. However, the key questions to be answered are (i) which of these factors lead to worsening inflammation in AD? and (ii) can a threshold of host damage resulting from the *S. aureus*–host interaction be defined, beyond which antibiotics prove beneficial? If the key host and microbial factors that determine these outcomes are identified, then targeting of these specific factors with novel immunotherapies or selective antimicrobial therapies may become a reality.^{14,85}

Host factors associated with *Staphylococcus aureus* colonization

Adults with AD who are colonized with *S. aureus* have more severe disease, and greater T helper type 2 (Th2) immune deviation, allergen sensitization and barrier dysfunction than noncolonized patients with AD.⁸⁶ Some studies have found that flaggrin mutations are associated with *S. aureus* colonization in AD, but others have not.^{86–88} The increased susceptibility to *S. aureus* colonization and infection in AD is multifactorial and driven by both skin barrier abnormalities and innate and adaptive immune responses (Fig. 7).

The impaired skin barrier

The impaired skin barrier in AD is characterized by reduced very-long-chain epidermal lipids, defective tight junctions, differentiation in protein deficiency (including from flaggrin

loss-of-function mutations), enhanced protease activity and increased skin-surface pH. This impaired barrier provides a favourable environment for *S. aureus* colonization.^{89–92} The deposition of stratum corneum (SC) fibronectin, to which *S. aureus* adheres, is increased in AD.^{26,93,94} *Staphylococcus aureus* clumping factor B binds to loricrin and cytokeratin 10 and promotes adhesion of *S. aureus* to the stratum corneum in AD.⁹⁵ Antimicrobial peptides (AMPs) such as β -defensins and cathelicidins are also reduced in AD lesions.⁹⁶

Type 2 inflammation

Type 2 inflammatory pathways, in which the cytokines interleukin (IL)-4 and IL-13 play a major role, drive inflammation in AD. Th2 cytokines reduce expression of important skin barrier proteins: flaggrin, loricrin and involucrin.^{97,98} The expression of fibronectin is increased by IL-4 and may facilitate *S. aureus* adherence in AD.⁹⁹ The failure to mount an appropriate AMP response in AD may also be due to the suppressive effects of IL-4 and IL-13, and may enhance *S. aureus* colonization further.^{12,13,100}

A recent pooled analysis of seven randomized, placebo-controlled dupilumab trials in adults with moderate-to-severe AD found that bacterial skin infections were significantly less common in the dupilumab groups than in the placebo group.¹⁰¹ Similarly, a meta-analysis of data from eight dupilumab trials found that patients treated with dupilumab had a lower risk of skin infection than those treated with placebo.¹⁰² The reduced rate of skin infection with dupilumab supports the role of a Th2-driven host skin barrier defect in infection in AD, which after treatment may become a less favourable environment for bacteria. This shift may be mediated by inhibition

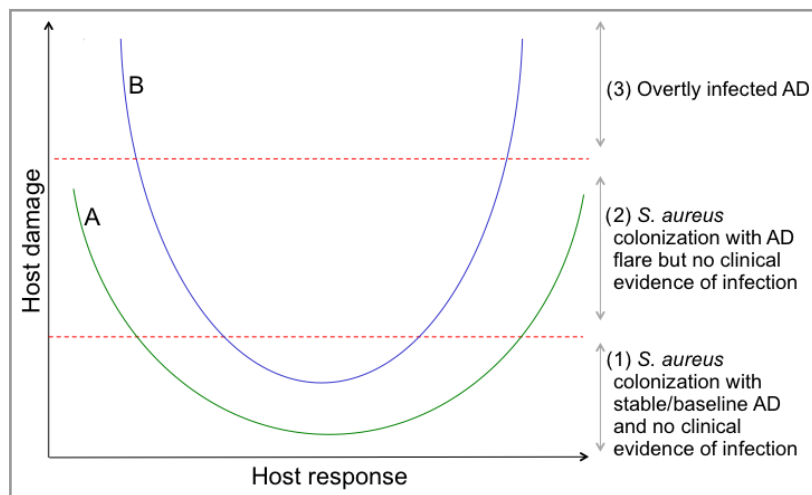

Fig 6. Hypothetical damage–response framework for *Staphylococcus aureus* in atopic dermatitis (AD).⁸² Different host–*S. aureus* interactions result in different damage–response relationships. Curves A and B represent the damage–response relationships of *S. aureus* with two different hosts or those of a single host with two different *S. aureus* strains. The outcome for the host depends on the strength of the host response to *S. aureus* or the virulence of *S. aureus*. During intermediate host responses neither interaction (A or B) causes clinical evidence of infection, as the amount of damage incurred by the host is insufficient (1). However, in the setting of weak or strong responses both interactions cause an AD flare (2) and interaction B causes overtly infected AD (3). The position of the curve is determined by multiple host and *S. aureus* factors.

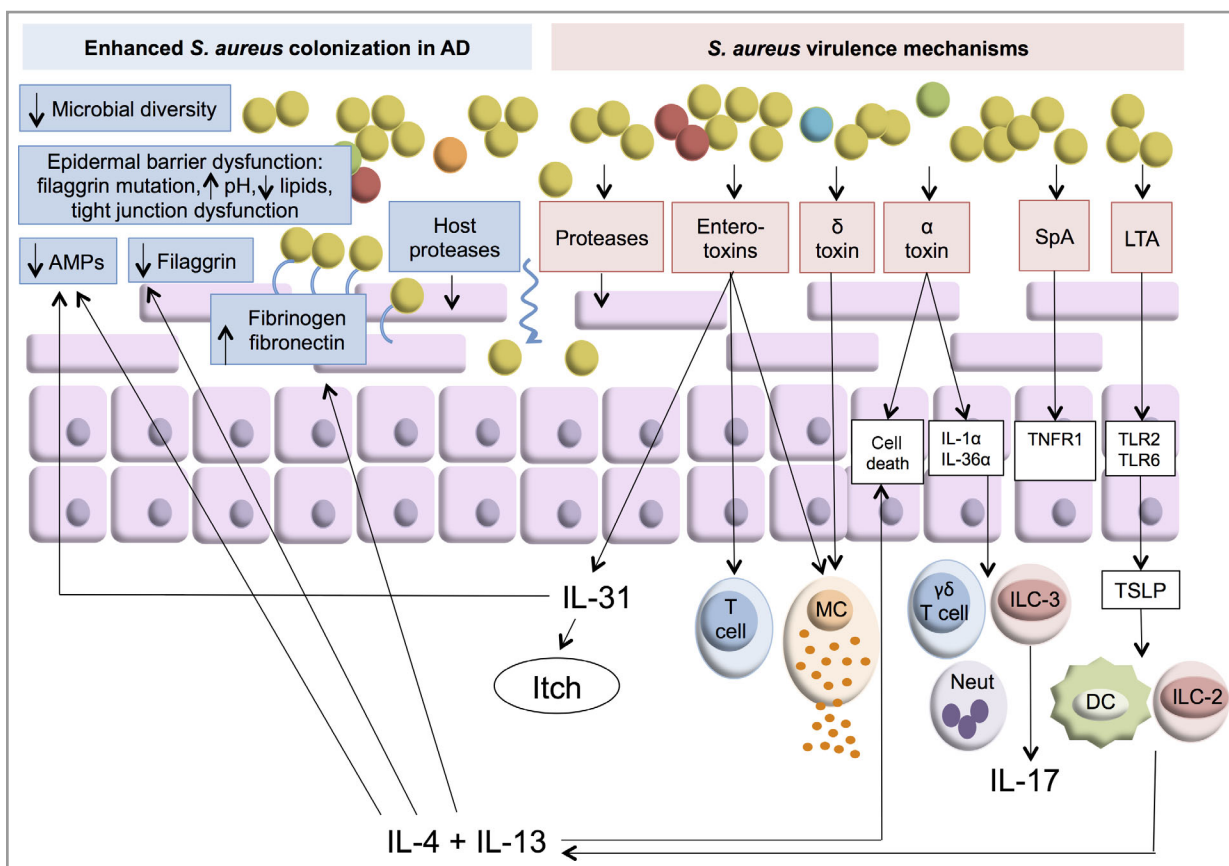

Fig 7. Possible mechanisms of *Staphylococcus aureus* colonization and virulence in atopic dermatitis (AD). *Staphylococcus aureus* colonization is increased in AD skin. This may be due to epidermal barrier dysfunction, reduced levels of antimicrobial peptides (AMPs), reduced microbial diversity or increased fibrinogen and fibronectin. Proteases produced by the host and *S. aureus* allow the bacteria to penetrate into the deeper layers of the skin. Staphylococcal enterotoxins (SEs) stimulate polyclonal T-cell responses, SE-specific IgE responses and interleukin (IL)-31 expression. α -Toxin can cause keratinocyte death and can activate keratinocyte IL-1 α and IL-36 α production to stimulate $\gamma\delta$ T cells, innate lymphoid cell (ILC)-3-mediated IL-17 release and neutrophil (Neut) recruitment. δ -Toxin causes mast cell (MC) degranulation. Staphylococcal protein A (SpA) activates proinflammatory pathways via tumour necrosis factor receptor 1 (TNFR1) on keratinocytes. *Staphylococcus aureus* lipoteichoic acid (LTA) and lipoproteins activate Toll-like receptor (TLR)2 and TLR6 to produce thymic stromal lymphopoietin (TSLP), which activates dendritic cells (DC) and ILC-2, leading to production of T helper cell (Th)2 cytokines.

of type 2 inflammatory cytokines, reduced scratching, or microbiome changes induced by dupilumab. Dupilumab treatment results in increased microbial diversity and decreased *S. aureus* abundance in AD.¹⁰³

The skin microbiome

Microbial diversity is reduced in AD and inversely correlates with disease severity.^{78,79,81} Skin commensal microbes, including coagulase-negative staphylococci (CoNS), may aid skin homeostasis and provide protection against *S. aureus*. Thus, the diminution of commensal skin microbiota with flares may promote *S. aureus* colonization and infection in AD. During flares of paediatric AD, both *Staphylococcus epidermidis* and *S. aureus* are increased, suggesting a compensatory role for *S. epidermidis*.⁷⁸ This skin commensal promotes AMP expression by cultured keratinocytes via Toll-like receptor 2 signalling.¹⁰⁴

Furthermore, *S. epidermidis* produces PSM γ and PSM δ , which enhance AMP effects and inhibit growth of *S. aureus* and group A *Streptococcus* *in vitro*.¹⁰⁵ Cutaneous application of antimicrobial CoNS strains to adults with AD decreased colonization by *S. aureus* within 24 h of a single application.¹⁴

In addition to inhibiting *S. aureus* colonization, CoNS also reduce *S. aureus*-driven skin inflammation. CoNS from healthy skin produce autoinducing peptides that inhibit the *S. aureus* accessory gene regulatory quorum sensing system, leading to reduced expression of the *S. aureus* virulence factor PSM α *in vitro* and reduced *S. aureus*-induced skin barrier damage in mice.¹⁶ *Cutibacterium acnes* suppresses growth of MRSA in mouse skin through glycerol fermentation, leading to short-chain fatty acid production and reduced bacterial intracellular pH.¹⁵ Treatment with the Gram-negative *Roseomonas mucosa*, collected from healthy human skin, inhibits the growth of *S. aureus* *in vitro* and results in reduced inner-ear thickness in a mouse

model of AD.¹⁰⁶ In human studies, spraying *R. mucosa* onto lesional AD skin of the antecubital area improved AD severity and reduced the need for topical corticosteroids.¹⁷ MRSA colonization is associated with reduced microbial diversity compared with methicillin-sensitive *S. aureus* colonization of AD lesional skin and greater decreases in the relative abundance of skin commensal bacteria, including *Cutibacterium*, *Streptococcus* and *Corynebacterium*.⁴⁷ Further research is needed to understand the interactions between *S. aureus* and commensal organisms, and how these organisms relate to host immune responses.

***Staphylococcus aureus* factors promoting colonization and virulence**

Staphylococcus aureus exacerbates AD by secreting virulence factors that affect the epidermis (leading to inflammation and skin barrier disruption) and factors that hamper innate and adaptive immune responses (Fig. 7). Staphylococcal superantigens activate polyclonal T-cell responses without prior antigen processing and by activating epithelial cells via CD40.^{107–109} Several of the staphylococcal enterotoxins can also act as allergens to stimulate staphylococcal exotoxin-specific IgE production.¹¹⁰ Staphylococcal enterotoxin B increases the expression of IL-31, which is well known to cause pruritus in AD.¹¹¹ IL-31 also suppresses filaggrin and AMP expression, resulting in increased *S. aureus* colonization.^{112,113} Superantigen-producing strains are found in over 80% of *S. aureus* isolates from patients with AD.¹¹⁴ MRSA produces higher levels of superantigen enterotoxins than methicillin-sensitive *S. aureus*.¹¹⁵

Additional toxins such as the staphylococcal PSMs, including δ -toxin and α -toxin, may additionally enhance the virulence of *S. aureus* in AD. The δ -toxin is a potent inducer of mast cell degranulation *in vitro* and in mouse models of AD.¹¹⁶ α -Toxin treatment of AD skin causes keratinocyte death, which is enhanced by IL-4 and IL-13.¹¹⁷ Recent studies have shown that α -toxin activates keratinocyte IL-1 α and IL-36 α production, which stimulates $\gamma\delta$ T cells, innate lymphoid cell (ILC)-3-mediated IL-17 release and neutrophil recruitment.^{118,119} Filaggrin protects keratinocytes by mediating the secretion of sphingomyelinase, an enzyme that reduces the number of α -toxin binding sites on the keratinocyte surface.¹²⁰ *Staphylococcus aureus* growth and virulence factor production are reduced in the presence of filaggrin breakdown products.¹²¹ These studies suggest that *S. aureus*-produced mediators potentiate the effects of *S. aureus* in AD, and filaggrin-deficient epidermis may be particularly susceptible to *S. aureus*.

Staphylococcal protein A activates proinflammatory pathways via tumour necrosis factor receptor 1 on keratinocytes.¹²² *Staphylococcus aureus* lipoteichoic acid and lipoproteins activate Toll-like receptors 2 and 6 to exacerbate AD and stimulate release of thymic stromal lymphopoietin (TSLP) from keratinocytes. TSLP activates dendritic cells and ILC-2, leading to further production of type 2 cytokines.^{12,123} *Staphylococcus aureus* proteases are required for penetration of the bacteria into the deeper layers of the skin and the induction of Th2 cytokine production.¹²⁴ *Staphylococcus aureus* also

stimulates keratinocytes to increase their endogenous protease activity.¹²⁵ Whole-genome sequencing of *S. aureus* has recently revealed higher levels of antimicrobial resistance genes in *S. aureus* isolates from children with AD than in those from healthy control children, suggesting additional potential *S. aureus* virulence mechanisms in AD.^{52,126}

Conclusions

Bacterial infection in AD is common and causes significant morbidity. Overt bacterial infection is easily recognized. However, less overt manifestation of infection may be more difficult to diagnose, especially given the greater risk of infection with flares (themselves associated with increased erythema and oozing), as well as the limited value of culture, given the high rates of colonization. Although we have some understanding of how *S. aureus* colonizes the skin and causes inflammation in AD, many questions related to this complex relationship remain unanswered. Further research is needed for better definition of features that distinguish infection from colonization. Future work of the International Eczema Council, through expert consensus statements, aims to provide guidance regarding the practical use of antimicrobial therapy in atopic dermatitis. Improving our understanding of *S. aureus* virulence mechanisms and downstream host immune mediators of *S. aureus*-driven inflammatory pathways may help to identify novel therapeutic targets for infection in AD.

References

- Hanifin JM, Rajka G. Diagnostic features of atopic dermatitis. *Acta Derm Venereol Suppl* 1980; **92**:44–7.
- Silverberg JI, Silverberg NB. Childhood atopic dermatitis and warts are associated with increased risk of infection: a US population-based study. *J Allergy Clin Immunol* 2014; **133**:1041–7.
- Narla S, Silverberg JI. Association between atopic dermatitis and serious cutaneous, multiorgan and systemic infections in US adults. *Ann Allergy Asthma Immunol* 2018; **120**:66–72.
- Langan SM, Abuabara K, Henrickson SE *et al.* Increased risk of cutaneous and systemic infections in atopic dermatitis – a cohort study. *J Invest Dermatol* 2017; **137**:1375–7.
- Brook I, Frazier EH, Yeager JK. Microbiology of infected atopic dermatitis. *Int J Dermatol* 1996; **35**:791–3.
- David T, Cambridge G. Bacterial infection and atopic eczema. *Arch Dis Child* 1986; **61**:20–3.
- Sugarman JL, Hersh AL, Okamura T *et al.* A retrospective review of streptococcal infections in pediatric atopic dermatitis. *Pediatr Dermatol* 2011; **28**:230–4.
- Altunbulakli C, Reiger M, Neumann AU *et al.* Relations between epidermal barrier dysregulation and *Staphylococcus* species-dominated microbiome dysbiosis in patients with atopic dermatitis. *J Allergy Clin Immunol* 2018; **142**:1643–7.
- Cork MJ, Danby SG, Vasilopoulos Y *et al.* Epidermal barrier dysfunction in atopic dermatitis. *J Invest Dermatol* 2009; **129**:1892–908.
- Hata TR, Gallo RL. Antimicrobial peptides, skin infections, and atopic dermatitis. *Semin Cutan Med Surg* 2008; **27**:144–50.
- Kuo I-H, Yoshida T, De Benedetto A, Beck LA. The cutaneous innate immune response in patients with atopic dermatitis. *J Allergy Clin Immunol* 2013; **131**:266–78.

- 12 Ong PY, Leung DYM. Bacterial and viral infections in atopic dermatitis: a comprehensive review. *Clin Rev Allergy Immunol* 2016; **51**:329–37.
- 13 Eyerich K, Pennino D, Scarponi C *et al.* IL-17 in atopic eczema: linking allergen-specific adaptive and microbial-triggered innate immune response. *J Allergy Clin Immunol* 2009; **123**:59–66.
- 14 Nakatsuji T, Chen TH, Narala S *et al.* Antimicrobials from human skin commensal bacteria protect against *Staphylococcus aureus* and are deficient in atopic dermatitis. *Sci Transl Med* 2017; **9**: eaah4680.
- 15 Shu M, Wang Y, Yu J *et al.* Fermentation of *Propionibacterium acnes*, a commensal bacterium in the human skin microbiome, as skin probiotics against methicillin-resistant *Staphylococcus aureus*. *PLOS ONE* 2013; **8**:e55380.
- 16 Williams MR, Costa SK, Zaramela LS *et al.* Quorum sensing between bacterial species on the skin protects against epidermal injury in atopic dermatitis. *Sci Transl Med* 2019; **11**:eaat8329.
- 17 Myles IA, Earland NJ, Anderson ED *et al.* First-in-human topical microbiome transplantation with *Roseomonas mucosa* for atopic dermatitis. *JCI Insight* 2018; **3**:120608.
- 18 Leung DYM. The role of *Staphylococcus aureus* in atopic eczema. *Acta Derm Venereol* 2008; Suppl. **216**:21–7.
- 19 Geoghegan JA, Irvine AD, Foster TJ. *Staphylococcus aureus* and atopic dermatitis: a complex and evolving relationship. *Trends Microbiol* 2018; **26**:484–97.
- 20 Benenson S, Zimhony O, Dahan D *et al.* Atopic dermatitis – a risk factor for invasive *Staphylococcus aureus* infections: two cases and review. *Am J Med* 2005; **118**:1048–51.
- 21 Patel D, Jahnke MN. Serious complications from *Staphylococcal aureus* in atopic dermatitis. *Pediatr Dermatol* 2015; **32**:792–6.
- 22 Serrano L, Patel KR, Silverberg JI. Association between atopic dermatitis and extracutaneous bacterial and mycobacterial infections: a systematic review and meta-analysis. *J Am Acad Dermatol* 2019; **80**:904–12.
- 23 Brenninkmeijer EEA, Schram ME, Leeftang MMG *et al.* Diagnostic criteria for atopic dermatitis: a systematic review. *Br J Dermatol* 2008; **158**:754–65.
- 24 Lyons JJ, Milner JD, Stone KD. Atopic dermatitis in children: clinical features, pathophysiology, and treatment. *Immunol Allergy Clin North Am* 2015; **35**:161–83.
- 25 Hanifin JM, Rogge JL. *Staphylococcal* infections in patients with atopic dermatitis. *Arch Dermatol* 1977; **113**:1383–6.
- 26 Lubbe J. Secondary infections in patients with atopic dermatitis. *Am J Clin Dermatol* 2003; **4**:641–54.
- 27 Leyden JJ, Baker DA. Localized herpes simplex infections in atopic dermatitis. *Arch Dermatol* 1979; **115**:311–12.
- 28 Wollenberg A, Zoch C, Wetzel S *et al.* Predisposing factors and clinical features of eczema herpeticum: a retrospective analysis of 100 cases. *J Am Acad Dermatol* 2003; **49**:198–205.
- 29 Peng WM, Jenneck C, Bussmann C *et al.* Risk factors of atopic dermatitis patients for eczema herpeticum. *J Invest Dermatol* 2007; **127**:1261–3.
- 30 Beck LA, Boguniewicz M, Hata T *et al.* Phenotype of atopic dermatitis subjects with a history of eczema herpeticum. *J Allergy Clin Immunol* 2009; **124**:260–9.
- 31 Traidl S, Kienlin P, Begemann G *et al.* Patients with atopic dermatitis and history of eczema herpeticum elicit herpes simplex virus-specific type 2 immune responses. *J Allergy Clin Immunol* 2018; **141**:1144–7.
- 32 Gao P-S, Rafaels NM, Hand T *et al.* Filaggrin mutations that confer risk of atopic dermatitis confer greater risk for eczema herpeticum. *J Allergy Clin Immunol* 2009; **124**:507–13.
- 33 Bin L, Kim BE, Brauweiler A *et al.* *Staphylococcus aureus* α -toxin modulates skin host response to viral infection. *J Allergy Clin Immunol* 2012; **130**:683–91.
- 34 De Benedetto A, Slifka MK, Rafaels NM *et al.* Reductions in claudin-1 may enhance susceptibility to herpes simplex virus 1 infections in atopic dermatitis. *J Allergy Clin Immunol* 2011; **128**:242–6.
- 35 Darabi K, Hostetler SG, Bechtel MA, Zirwas M. The role of *Malassezia* in atopic dermatitis affecting the head and neck of adults. *J Am Acad Dermatol* 2009; **60**:125–36.
- 36 Johansson C, Sandstrom MH, Bartosik J *et al.* Atopy patch test reactions to *Malassezia* allergens differentiate subgroups of atopic dermatitis patients. *Br J Dermatol* 2003; **148**:479–88.
- 37 Glatz M, Bosshard P, Schmid-Grendelmeier P. The role of fungi in atopic dermatitis. *Immunol Allergy Clin North Am* 2017; **37**:63–74.
- 38 Tsakok T, Schulenburg H, Smith C *et al.* The role of yeast in atopic dermatitis revisited: a critical appraisal. *Curr Dermatol Rep* 2015; **4**:228–40.
- 39 Schmid-Grendelmeier P, Fluckiger S, Disch R *et al.* IgE-mediated and T cell-mediated autoimmunity against manganese superoxide dismutase in atopic dermatitis. *J Allergy Clin Immunol* 2005; **115**:1068–75.
- 40 Balaji H, Heratizadeh A, Wichmann K *et al.* *Malassezia sympodialis* thioredoxin-specific T cells are highly cross-reactive to human thioredoxin in atopic dermatitis. *J Allergy Clin Immunol* 2011; **128**:92–9.
- 41 Morita E, Hide M, Yoneya Y *et al.* An assessment of the role of *Candida albicans* antigen in atopic dermatitis. *J Dermatol* 1999; **26**:282–7.
- 42 Kaufman BP, Guttman-Yassky E, Alexis AF. Atopic dermatitis in diverse racial and ethnic groups – variations in epidemiology, genetics, clinical presentation and treatment. *Exp Dermatol* 2018; **27**:340–57.
- 43 Silverberg NB. Typical and atypical clinical appearance of atopic dermatitis. *Clin Dermatol* 2017; **35**:354–9.
- 44 Ben-Gashir MA, Seed PT, Hay RJ. Reliance on erythema scores may mask severe atopic dermatitis in black children compared with their white counterparts. *Br J Dermatol* 2002; **147**:920–5.
- 45 Vachiramon V, Tey HL, Thompson AE, Yosipovitch G. Atopic dermatitis in African American children: addressing unmet needs of a common disease. *Pediatr Dermatol* 2012; **29**:395–402.
- 46 Merriman JA, Mueller EA, Cahill MP *et al.* Temporal and racial differences associated with atopic dermatitis *Staphylococcus aureus* and encoded virulence factors. *mSphere* 2016; **1**:e00295–16.
- 47 Shi B, Leung DYM, Taylor PA, Li H. Methicillin-resistant *Staphylococcus aureus* colonization is associated with decreased skin commensal bacteria in atopic dermatitis. *J Invest Dermatol* 2018; **138**:1668–71.
- 48 Suh L, Coffin S, Leckerman KH *et al.* Methicillin-resistant *Staphylococcus aureus* colonization in children with atopic dermatitis. *Pediatr Dermatol* 2008; **25**:528–34.
- 49 Warner JA, McGirt LY, Beck LA. Biomarkers of Th2 polarity are predictive of staphylococcal colonization in subjects with atopic dermatitis. *Br J Dermatol* 2009; **160**:183–5.
- 50 Arkwright PD, Daniel TO, Sanyal D *et al.* Age-related prevalence and antibiotic resistance of pathogenic staphylococci and streptococci in children with infected atopic dermatitis at a single-specialty center. *Arch Dermatol* 2002; **138**:939–41.
- 51 Harkins CP, McAleer MA, Bennett D *et al.* The widespread use of topical antimicrobials enriches for resistance in *Staphylococcus aureus* isolated from patients with atopic dermatitis. *Br J Dermatol* 2018; **179**:951–8.
- 52 Park JM, Jo JH, Jin H *et al.* Change in antimicrobial susceptibility of skin-colonizing *Staphylococcus aureus* in Korean patients with

- atopic dermatitis during ten-year period. *Ann Dermatol* 2016; **28**:470–8.
- 53 Jung MY, Chung JY, Lee HY *et al.* Antibiotic susceptibility of *Staphylococcus aureus* in atopic dermatitis: current prevalence of methicillin-resistant *Staphylococcus aureus* in Korea and treatment strategies. *Ann Dermatol* 2015; **27**:398–403.
 - 54 Chung HJ, Jeon HS, Sung H *et al.* Epidemiological characteristics of methicillin-resistant *Staphylococcus aureus* isolates from children with eczematous atopic dermatitis lesions. *J Clin Microbiol* 2008; **46**:991–5.
 - 55 Gomes PLR, Malavige GN, Fernando N *et al.* Characteristics of *Staphylococcus aureus* colonization in patients with atopic dermatitis in Sri Lanka. *Clin Exp Dermatol* 2011; **36**:195–200.
 - 56 Salgado CD, Farr BM, Calfee DP. Community-acquired methicillin-resistant *Staphylococcus aureus*: a meta-analysis of prevalence and risk factors. *Clin Infect Dis* 2003; **36**:131–9.
 - 57 Balma-Mena A, Lara-Corrales I, Zeller J *et al.* Colonization with community-acquired methicillin-resistant *Staphylococcus aureus* in children with atopic dermatitis: a cross-sectional study. *Int J Dermatol* 2011; **50**:682–8.
 - 58 Matiz C, Tom WL, Eichenfield LF *et al.* Children with atopic dermatitis appear less likely to be infected with community acquired methicillin-resistant *Staphylococcus aureus*: the San Diego experience. *Pediatr Dermatol* 2011; **28**:6–11.
 - 59 Totte JEE, van der Feltz WT, Hennekam M *et al.* Prevalence and odds of *Staphylococcus aureus* carriage in atopic dermatitis: a systematic review and meta-analysis. *Br J Dermatol* 2016; **175**:687–95.
 - 60 Aly R, Maibach HI, Shinefield HR. Microbial flora of atopic dermatitis. *Arch Dermatol* 1977; **113**:780–2.
 - 61 Leyden JJ, Marples RR, Kligman AM. *Staphylococcus aureus* in the lesions of atopic dermatitis. *Br J Dermatol* 1974; **90**:525–30.
 - 62 Goodyear HM, Watson PJ, Egan SA *et al.* Skin microflora of atopic eczema in first time hospital attenders. *Clin Exp Dermatol* 1993; **18**:300–4.
 - 63 Ewing CI, Ashcroft C, Gibbs AC *et al.* Flucloxacillin in the treatment of atopic dermatitis. *Br J Dermatol* 1998; **138**:1022–9.
 - 64 Matsui K, Nishikawa A, Suto H *et al.* Comparative study of *Staphylococcus aureus* isolated from lesional and non-lesional skin of atopic dermatitis patients. *Microbiol Immunol* 2000; **44**:945–7.
 - 65 Polano M, De Vries H. Analysis of the results obtained in the treatment of atopic dermatitis with corticosteroid and neomycin containing ointments. *Dermatologica* 1960; **120**:191–9.
 - 66 Lever R, Hadley K, Downey D, Mackie R. Staphylococcal colonization in atopic dermatitis and the effect of topical mupirocin therapy. *Br J Dermatol* 1988; **119**:189–98.
 - 67 Ramsay CA, Savoie JM, Gilbert M *et al.* The treatment of atopic dermatitis with topical fusidic acid and hydrocortisone acetate. *J Eur Acad Dermatol Venereol* 1996; **7** (Suppl. 1):S15–22.
 - 68 Leyden JJ, Kligman AM. The case for steroid–antibiotic combinations. *Br J Dermatol* 1977; **96**:179–87.
 - 69 Dhar S, Kanwar AJ, Kaur S *et al.* Role of bacterial flora in the pathogenesis and management of atopic dermatitis. *Indian J Med Res* 1992; **95**:234–8.
 - 70 Breuer K, Haussler S, Kapp A, Werfel T. *Staphylococcus aureus*: colonizing features and influence of an antibacterial treatment in adults with atopic dermatitis. *Br J Dermatol* 2002; **147**:55–61.
 - 71 Hjorth N, Schmidt K, Thomsen K. Fusidic acid plus betamethasone in infected or potentially infected eczema. *Pharmatherapeutica* 1985; **4**:126–31.
 - 72 Bath-Hextall FJ, Birnie AJ, Ravenscroft JC, Williams HC. Interventions to reduce *Staphylococcus aureus* in the management of atopic eczema: an updated Cochrane review. *Br J Dermatol* 2010; **163**:12–26.
 - 73 Nilsson EJ, Henning CG, Magnusson J. Topical corticosteroids and *Staphylococcus aureus* in atopic dermatitis. *J Am Acad Dermatol* 1992; **27**:29–34.
 - 74 Nilsson E, Henning C, Hjørleifsson ML. Density of the microflora in hand eczema before and after topical treatment with a potent corticosteroid. *J Am Acad Dermatol* 1986; **15**:192–7.
 - 75 Travers JB, Kozman A, Yao Y *et al.* Treatment outcomes of secondarily impetiginized pediatric atopic dermatitis lesions and the role of oral antibiotics. *Pediatr Dermatol* 2012; **29**:289–96.
 - 76 Tauber M, Balica S, Hsu C-Y *et al.* *Staphylococcus aureus* density on lesional and nonlesional skin is strongly associated with disease severity in atopic dermatitis. *J Allergy Clin Immunol* 2016; **137**:1272–4.
 - 77 Williamson P, Kligman AM. A new method for the quantitative investigation of cutaneous bacteria. *J Invest Dermatol* 1965; **45**:498–503.
 - 78 Kong HH, Oh J, Deming C *et al.* Temporal shifts in the skin microbiome associated with disease flares and treatment in children with atopic dermatitis. *Genome Res* 2012; **22**:850–9.
 - 79 Byrd AL, Deming C, Cassidy SKB *et al.* *Staphylococcus aureus* and *Staphylococcus epidermidis* strain diversity underlying pediatric atopic dermatitis. *Sci Transl Med* 2017; **9**:eaal4651.
 - 80 Totte JEE, Pardo LM, Fieten KB *et al.* Nasal and skin microbiomes are associated with disease severity in paediatric atopic dermatitis. *Br J Dermatol* 2019; **181**:796–804.
 - 81 Li W, Xu X, Wen H *et al.* Inverse association between the skin and oral microbiota in atopic dermatitis. *J Invest Dermatol* 2019; **139**:1779–87.
 - 82 Casadevall A, Pirofski L. The damage–response framework of microbial pathogenesis. *Nat Rev Microbiol* 2003; **1**:17–24.
 - 83 Casadevall A, Pirofski L. What is a host? Attributes of individual susceptibility. *Infect Immun* 2018; **86**:1–12.
 - 84 Pirofski L, Casadevall A. The meaning of microbial exposure, infection, colonisation, and disease in clinical practice. *Lancet Infect Dis* 2002; **2**:628–35.
 - 85 Clowry J, Irvine AD, McLoughlin RM. Next-generation anti-*Staphylococcus aureus* vaccines: a potential new therapeutic option for atopic dermatitis? *J Allergy Clin Immunol* 2019; **143**:78–81.
 - 86 Simpson EL, Villarreal M, Jepson B *et al.* Atopic dermatitis subjects colonized with *Staphylococcus aureus* have a distinct phenotype and endotype. *J Invest Dermatol* 2018; **138**:2224–33.
 - 87 Clausen M-L, Edslev SM, Andersen PS *et al.* *Staphylococcus aureus* colonization in atopic eczema and its association with flaggrin gene mutations. *Br J Dermatol* 2017; **177**:1394–400.
 - 88 Berents TL, Carlsen KCL, Mowinckel P *et al.* Skin barrier function and *Staphylococcus aureus* colonization in vestibulum nasi and fauces in healthy infants and infants with eczema: a population-based cohort study. *PLOS ONE* 2015; **10**:e0130145.
 - 89 Palmer CNA, Irvine AD, Terron-Kwiatkowski A *et al.* Common loss-of-function variants of the epidermal barrier protein filaggrin are a major predisposing factor for atopic dermatitis. *Nat Genet* 2006; **38**:441–6.
 - 90 Fluhr JW, Elias PM. Stratum corneum pH: formation and function of the ‘acid mantle’. *Exog Dermatol* 2002; **1**:163–75.
 - 91 Miller SJ, Aly R, Shinefield HR, Elias PM. In vitro and in vivo antistaphylococcal activity of human stratum corneum lipids. *Arch Dermatol* 1988; **124**:209–15.
 - 92 Georas SN, Cheadle C, Berger AE. Tight junction defects in atopic dermatitis. *J Allergy Clin Immunol* 2012; **127**:773–86.
 - 93 Cho SH, Strickland I, Boguniewicz M, Leung DY. Fibronectin and fibrinogen contribute to the enhanced binding of *Staphylococcus aureus* to atopic skin. *J Allergy Clin Immunol* 2001; **108**:269–74.

- 94 Foster TJ, Geoghegan JA, Ganesh VK, Hook M. Adhesion, invasion and evasion: the many functions of the surface proteins of *Staphylococcus aureus*. *Nat Rev Microbiol* 2014; **12**:49–62.
- 95 Fleury OM, McAleer MA, Feuillie C *et al.* Clumping factor B promotes adherence of *Staphylococcus aureus* to corneocytes in atopic dermatitis. *Infect Immun* 2017; **85**:e00994–16.
- 96 Ong PY, Ohtake T, Brandt C *et al.* Endogenous antimicrobial peptides and skin infections in atopic dermatitis. *N Engl J Med* 2002; **347**:1151–60.
- 97 Howell MD, Gallo RL, Boguniewicz M *et al.* Cytokine milieu of atopic dermatitis skin subverts the innate immune response to vaccinia virus. *Immunity* 2006; **24**:341–8.
- 98 Kim BE, Leung DYM, Boguniewicz M, Howell MD. Loricrin and involucrin expression is down-regulated by Th2 cytokines through STAT-6. *Clin Immunol* 2008; **126**:332–7.
- 99 Postlethwaite AE, Holness MA, Katai H, Raghov R. Human fibroblasts synthesize elevated levels of extracellular matrix proteins in response to interleukin 4. *J Clin Invest* 1992; **90**:1479–85.
- 100 Nomura I, Goleva E, Howell MD *et al.* Cytokine milieu of atopic dermatitis, as compared to psoriasis, skin prevents induction of innate immune response genes. *J Immunol* 2003; **171**:3262–9.
- 101 Eichenfield LF, Bieber T, Beck LA *et al.* Infections in dupilumab clinical trials in atopic dermatitis: a comprehensive pooled analysis. *Am J Clin Dermatol* 2019; **20**:443–56.
- 102 Ou Z, Chen C, Chen A *et al.* Adverse events of dupilumab in adults with moderate-to-severe atopic dermatitis: a meta-analysis. *Int Immunopharmacol* 2018; **54**:303–10.
- 103 Callewaert C, Nakatsuji T, Knight R *et al.* IL-4R α blockade by dupilumab decreases *Staphylococcus aureus* colonization and increases microbial diversity in atopic dermatitis. *J Invest Dermatol* 2019; doi: 10.1016/j.jid.2019.05.024.
- 104 Lai Y, Cogen AL, Radek KA *et al.* Activation of TLR2 by a small molecule produced by *Staphylococcus epidermidis* increases antimicrobial defense against bacterial skin infections. *J Invest Dermatol* 2010; **130**:2211–21.
- 105 Cogen AL, Yamasaki K, Sanchez KM *et al.* Selective antimicrobial action is provided by phenol-soluble modulins derived from *Staphylococcus epidermidis*, a normal resident of the skin. *J Invest Dermatol* 2010; **130**:192–200.
- 106 Myles IA, Williams KW, Reckhow JD *et al.* Transplantation of human skin microbiota in models of atopic dermatitis. *JCI Insight* 2016; **1**:86955.
- 107 Saloga J, Gelfand E, Knop J. Superantigens. *Exp Dermatol* 1996; **5**:65–72.
- 108 Schlievert PM, Cahill MP, Hostager BS *et al.* Staphylococcal superantigens stimulate epithelial cells through CD40 to produce chemokines. *MBio* 2019; **10**:e00214–19.
- 109 Stach CS, Herrera A, Schlievert PM. Staphylococcal superantigens interact with multiple host receptors to cause serious diseases. *Immunol Res* 2014; **59**:177–81.
- 110 Leung DY, Harbeck R, Bina P *et al.* Presence of IgE antibodies to staphylococcal exotoxins on the skin of patients with atopic dermatitis. Evidence for a new group of allergens. *J Clin Invest* 1993; **92**:1374–80.
- 111 Sonkoly E, Muller A, Lauerma AI *et al.* IL-31: a new link between T cells and pruritus in atopic skin inflammation. *J Allergy Clin Immunol* 2006; **117**:411–17.
- 112 Cornelissen C, Marquardt Y, Czaja K *et al.* IL-31 regulates differentiation and filaggrin expression in human organotypic skin models. *J Allergy Clin Immunol* 2012; **129**:426–33.
- 113 van Drongelen V, Haisma EM, Out-Luiting JJ *et al.* Reduced filaggrin expression is accompanied by increased *Staphylococcus aureus* colonization of epidermal skin models. *Clin Exp Allergy* 2014; **44**:1515–24.
- 114 Leung DYM, Hanifin JM, Pariser DM *et al.* Effects of pimecrolimus cream 1% in the treatment of patients with atopic dermatitis who demonstrate a clinical insensitivity to topical corticosteroids: a randomized, multicentre vehicle-controlled trial. *Br J Dermatol* 2009; **161**:435–43.
- 115 Schlievert PM, Strandberg KL, Lin YC *et al.* Secreted virulence factor comparison between methicillin-resistant and methicillin-sensitive *Staphylococcus aureus*, and its relevance to atopic dermatitis. *J Allergy Clin Immunol* 2010; **125**:39–49.
- 116 Nakamura Y, Oscherwitz J, Cease KB *et al.* *Staphylococcus delta-toxin* induces allergic skin disease by activating mast cells. *Nature* 2013; **503**:397–401.
- 117 Brauweiler AM, Goleva E, Leung DYM. Th2 cytokines increase *Staphylococcus aureus* alpha toxin-induced keratinocyte death through the signal transducer and activator of transcription 6 (STAT6). *J Invest Dermatol* 2014; **134**:2114–21.
- 118 Nakagawa S, Matsumoto M, Katayama Y *et al.* *Staphylococcus aureus* virulent PSM α peptides induce keratinocyte alarmin release to orchestrate IL-17-dependent skin inflammation. *Cell Host Microbe* 2017; **22**:667–77.
- 119 Liu H, Archer NK, Dillen CA *et al.* *Staphylococcus aureus* epicutaneous exposure drives skin inflammation via IL-36-mediated T-cell responses. *Cell Host Microbe* 2017; **22**:653–66.
- 120 Brauweiler AM, Bin L, Kim BE *et al.* Filaggrin-dependent secretion of sphingomyelinase protects against staphylococcal alpha-toxin-induced keratinocyte death. *J Allergy Clin Immunol* 2013; **131**:421–2.
- 121 Miajlovic H, Fallon PG, Irvine AD, Foster TJ. Effect of filaggrin breakdown products on growth of and protein expression by *Staphylococcus aureus*. *J Allergy Clin Immunol* 2010; **126**:1184–90.
- 122 Classen A, Kalali BN, Schnopp C *et al.* TNF receptor I on human keratinocytes is a binding partner for staphylococcal protein A resulting in the activation of NF kappa B, AP-1, and downstream gene transcription. *Exp Dermatol* 2011; **20**:48–52.
- 123 Vu AT, Baba T, Chen X *et al.* *Staphylococcus aureus* membrane and diacylated lipopeptide induce thymic stromal lymphopoietin in keratinocytes through the Toll-like receptor 2–Toll-like receptor 6 pathway. *J Allergy Clin Immunol* 2010; **126**:985–93.
- 124 Nakatsuji T, Chen TH, Two AM *et al.* *Staphylococcus aureus* exploits epidermal barrier defects in atopic dermatitis to trigger cytokine expression. *J Invest Dermatol* 2016; **136**:2192–200.
- 125 Williams MR, Nakatsuji T, Sanford JA *et al.* *Staphylococcus aureus* induces increased serine protease activity in keratinocytes. *J Invest Dermatol* 2017; **137**:377–84.
- 126 Harkins CP, Holden MTG, Irvine AD. Antimicrobial resistance in atopic dermatitis. *Ann Allergy Asthma Immunol* 2018; **122**:236–40.

Appendix

Conflicts of interest: A.S.P. is an investigator for AbbVie, AnaptysBio, Castle Creek, Eli Lilly, Galderma, Incyte, Janssen, LEO, Novartis and Regeneron; and a consultant for AbbVie, Amgen, Asana, Castle Creek, Dermavant, Dermira, Galderma, Eli Lilly, Forte, LEO, Matrisys, Menlo, Morphosys/Galapagos, Novartis, Patagonia, Pfizer, Pierre Fabre, Regeneron, Sanofi Genzyme and UCB. L.A.B. is an investigator for AbbVie, Eli Lilly, LEO Pharma, Pfizer and Regeneron; and a consultant for AbbVie, Allakos, Arena Pharma, AstraZeneca, Connect

Biopharma, Incyte, LEO Pharma, Lilly, Novan, Novartis, Pfizer, Regeneron, Sanofi and UCB; and has stock in Pfizer and Medtronic. S.D. is a key opinion leader and member of the scientific advisory boards of Galderma India, Sun Pharma, ALKEM Pharma, Curatio Health Care, BIOCON Pharma and Sanofi India. G.G. has been principal investigator in clinical trials sponsored by and/or and has received personal fees from AbbVie, Abiogen, Almirall, Amgen, Biogen, Celgene, Eli Lilly, Genzyme, LEO Pharma, Menlo Therapeutics, Novartis, Pfizer, Regeneron, Samsung, Sandoz and Sanofi. A.D.I. is a coinvestigator of the U.K. National Institute for Health Research-funded TREAT trial (ISRCTN15837754) and the U.K.–Irish Atopic Eczema Systemic Therapy Register (A-STAR; ISRCTN11210918). He is a principal investigator in the European Union Horizon 2020-funded BIOMAP Consortium (<http://www.biomap-imi.eu>). He has received consulting fees from AbbVie, Genentech, Janssen, LEO Pharma, Novartis, Regeneron, Sanofi Genzyme and Pfizer. P.S. has consulted in the past for Sanofi (11 October 2017) and AbbVie (4 December 2017) (unpaid) and is involved in performing clinical trials with many pharmaceutical companies that manufacture drugs used for the treatment of conditions including psoriasis and atopic dermatitis, for which financial compensation is paid to the department. J.S. has been an investigator, consultant or advisor for AbbVie, Amgen, Eli Lilly, Janssen/JNJ,

Meda, Novartis, Pfizer, Pierre Fabre and Sanofi. J.P.T. is an advisor for Sanofi-Genzyme, Pfizer, AbbVie, LEO Pharma and Eli Lilly & Co; and an investigator for AbbVie, LEO Pharma, Eli Lilly & Co and Sanofi-Genzyme, presently for Sanofi-Genzyme, LEO Pharma and Regeneron. C.V. is an investigator and lecturer for LEO Pharma, Sanofi-Genzyme, AbbVie, Galapagos, Novartis and Pfizer. T.W., as principal investigator of the German TREAT registry on atopic dermatitis, has received honoraria for invited talks or scientific advice and research grants from AbbVie, Almirall, ALK Scherax, Astellas, Janssen/JNJ, LEO, Lilly, Meda, Novartis, Pfizer, Regeneron/Sanofi, Roche, Stallergen, Takeda and Ziarco. A.W. has been an investigator, advisor or lecturer for AbbVie, Almirall, Chugai, Eli Lilly, Galapagos, Galderma, LEO Pharma, MedImmune, Novartis, Pfizer, Pierre Fabre, Regeneron and Sanofi-Aventis. M.D. is a consultant, investigator, scientific advisory board member and/or lecturer for AbbVie, Eli Lilly, Galapagos, LEO Pharma, Novartis, Pfizer, La Roche-Posay, Regeneron Pharmaceuticals, Sanofi-Genzyme, Almirall and Pierre Fabre. C.F. is chief investigator of the U.K. NIHR-funded TREAT and SOFTER trials, and A-STAR. He is also a principal investigator in the European Union Horizon 2020-funded BIOMAP Consortium. His department has also received funding from Sanofi-Genzyme for skin microbiome work.